

Correction

Re: Fatal intravenous misuse of transdermal fentanyl (*Med J Aust* 2002; 177: 552-553) by Mark D Reeves and Corinne J Ginifer. In Box 2A (*page* 553), the computed tomography scan of the brain was not the correct image. The correct image is given below. □



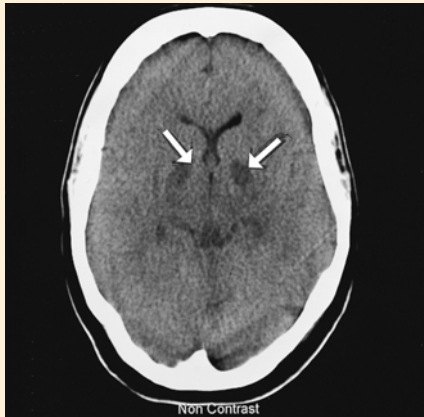

A: Brain — arrows indicate areas of low attenuation in basal ganglia.